Cerebrospinal Fluid Markers of Neurodegeneration Associated with Postoperative Delirium in an Older Elective Arthroplasty Population

Aoife Sweeney, PhD¹, Anthony Peter Passmore, PhD, FRCP, MD^{1,2}, David Beverland, FRCS², Bernadette McGuinness, PhD, MRCP, FRCPI, FRCP, MD^{1,2}, Daniel F McAuley, FRCP³, Tim Mawhinney, BSc², Seamus O'Brien, PhD², Jonathan M Schott, MD, FRCP⁴, Amanda Heslegrave, PhD⁵, Henrik Zetterberg, MD, PhD^{6,7,8,9} and Emma L Cunningham, MRCP, PhD^{1,2}.

(1) Ageing Research Group, Centre for Public Health, Queen's United Kingdom, (2) Belfast, United Kingdom, (2) Belfast, United Kingdom, (2) Belfast, United Kingdom, (3) Wellcome-Wolfson Institute for Experimental Medicine, (4) Dementia Research Centre, UCL Queen Square Institute of Neurology, London, United Kingdom, (5) UCL Queen Square Institute at UCL, London, United Kingdom, (7) Institute of Neuroscience and Physiology, Sahlgrenska Academy, University of Gothenburg, Gothenburg, Sweden, (9) Hong Kong Neurodegenerative Diseases, Clear Water Bay, Hong Kong, China

Background **Postoperative Delirium** elective orthopaedic surgery [2]. 1 in 6 **Post-operative** Delirium clear to what extent POD is due to underlying neurodegeneration. This study Aims

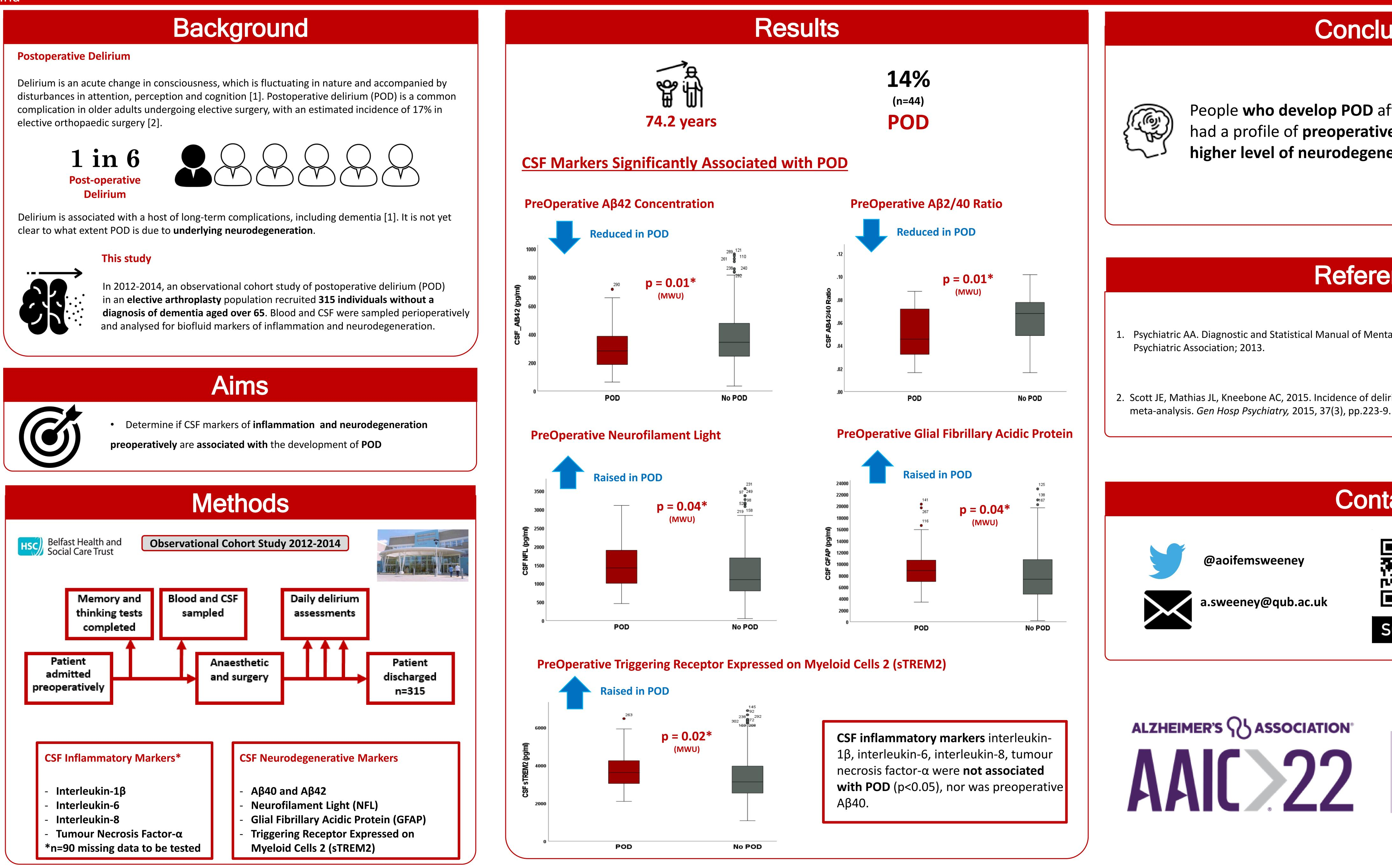







Conclusion

People who develop POD after elective arthroplasty surgery had a profile of **preoperative CSF markers** in keeping with a higher level of neurodegeneration.

References

Psychiatric AA. Diagnostic and Statistical Manual of Mental Disorders. In: 5th ed. Washington, DC: American

2. Scott JE, Mathias JL, Kneebone AC, 2015. Incidence of delirium following total joint replacement in older adults: a

Contact



Got a question? Scan here to contact me!



